

## NO. 093 Sialolithiasis

<ul style="list-style-type: none"><li>➤ 低倍下可見口腔上皮下之 salivary duct 有擴張的情形(dilation of duct)。</li><li>➤ Duct 中間有紫色的碎片即為結石 (sialolith) · 因未進行脫鈣處理 · 導致鈣化硬組織無法完整收下。</li><li>➤ Ductal epithelium 可能會出現 squamous、mucous 或 oncocytic metaplasia。本片中可見 mucous 與 oncocytic metaplasia。</li><li>➤ 可見許多發炎細胞與細菌的菌落。</li></ul>	<p>標記重點：</p> <ol style="list-style-type: none"><li>1. Oral epithelium (Fig. 1 red ↑)</li><li>2. Sialolith (Fig. 1 yellow ↑)</li><li>3. Inflammatory cells with non-specific bacterial colonies (Fig. 1&amp;2 blue ↑)</li><li>4. Mucous metaplasia (Fig. 2 red ↑)</li><li>5. Oncocytic metaplasia (Fig. 3 green ↑)</li></ol>
---	---

Fig. 1

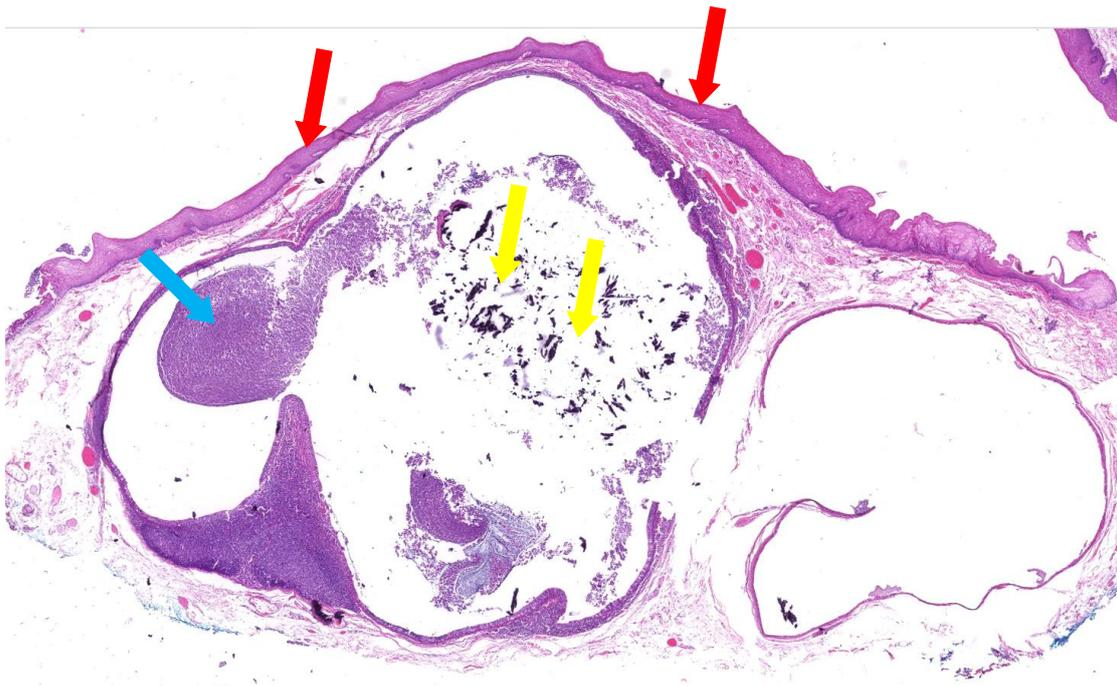

Fig. 2

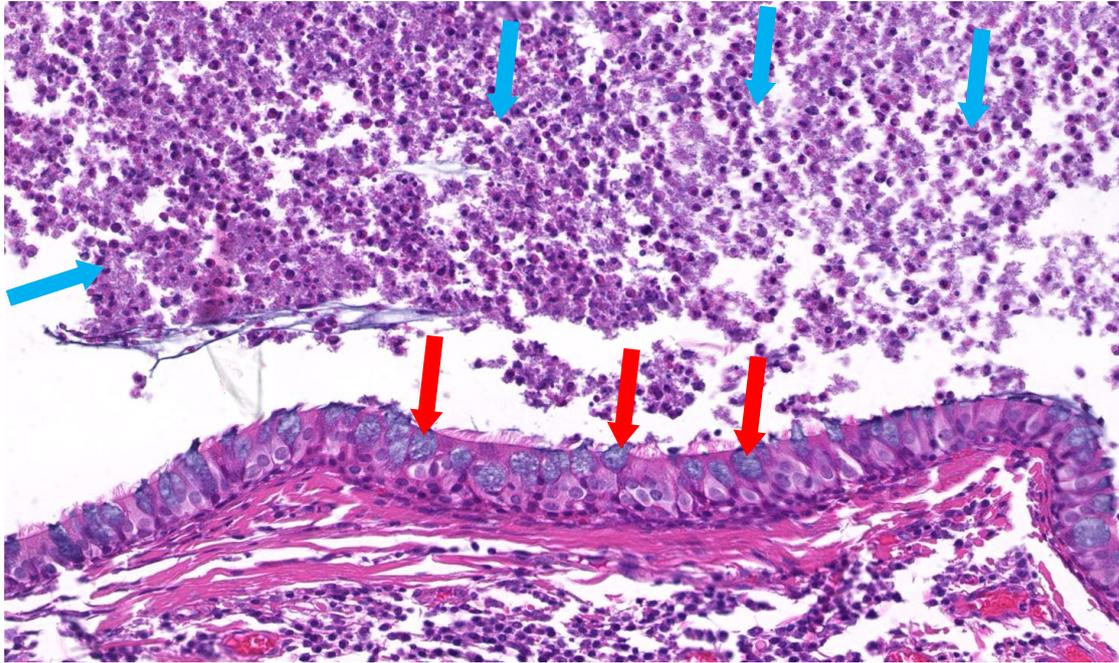

Fig. 3

