

NO. 073 Giant cell granuloma · central

➤ 可見許多 multinucleated giant cells ➤ 背景為 granulation tissue of ovoid to spindle shaped fibroblasts (眾多的背景細胞) ➤ 有許多血管增生，也可見許多 RBC ➤ 由於是 central type，因此可見到骨頭。此 case 因為未經過脫鈣程序，骨頭呈現深紫色，骨細胞細節較不清楚。	標記重點： 1. 可由周圍是 bone 知為 central type (Fig. 1 blue ↑) 2. Multinucleated giant cells (Fig. 2&3 yellow ↑) 3. Blood vessel proliferation (Fig. 3 green ↑) 4. Granulation tissue of ovoid to spindle shaped fibroblasts (Fig. 2&3 red ↑)
--	---

Fig. 1

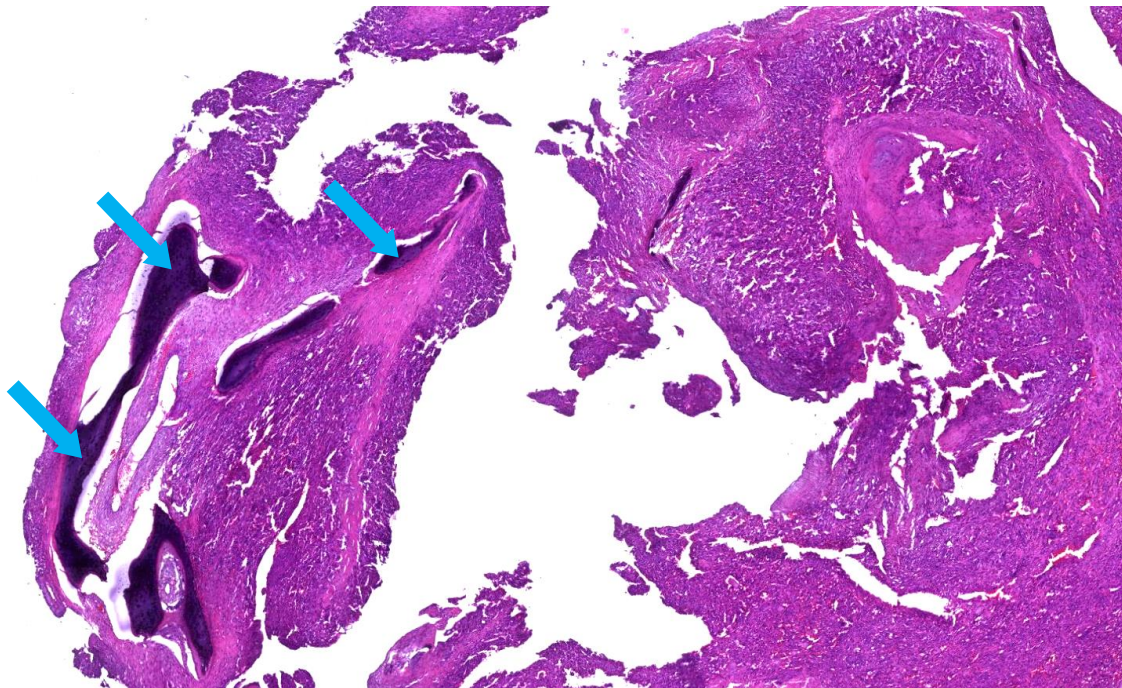

Fig. 2

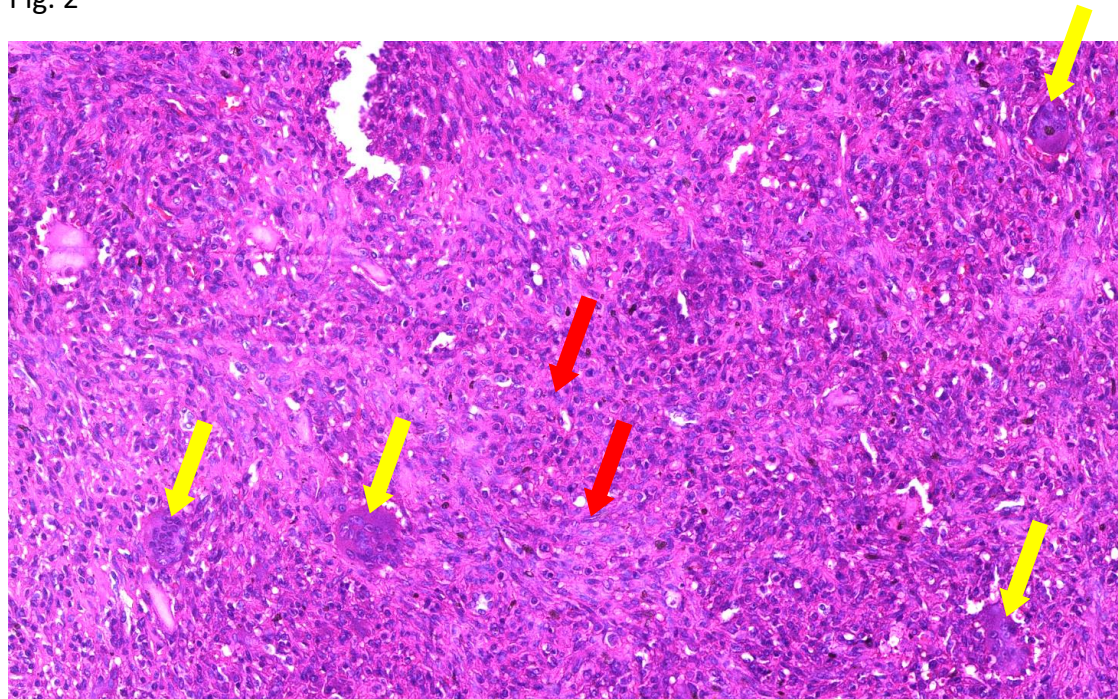

Fig. 3

