

NO. 056 Kimura disease

<ul style="list-style-type: none">➤ 此片並非淋巴結，周遭可見許多骨骼肌。➤ 低倍下可見大量 lymphoid tissue 增生，伴隨許多 follicles with germinal centers 出現。➤ 高倍下可見有許多新生血管，其血管壁上可見不成熟的內皮細胞。➤ 高倍下有大量的嗜酸性球(eosinophil)浸潤，甚至有 eosinophilic microabscess。	<p>標記重點：</p> <ol style="list-style-type: none">1. Follicles with germinal centers (Fig. 1 blue ↑)2. Vascular hyperplasia (Fig. 2 yellow ↑)3. Eosinophilic microabscesses (Fig. 2,3 green ↑)4. Skeletal muscle bundles (Fig. 1 red ↑)
---	---

Fig. 1

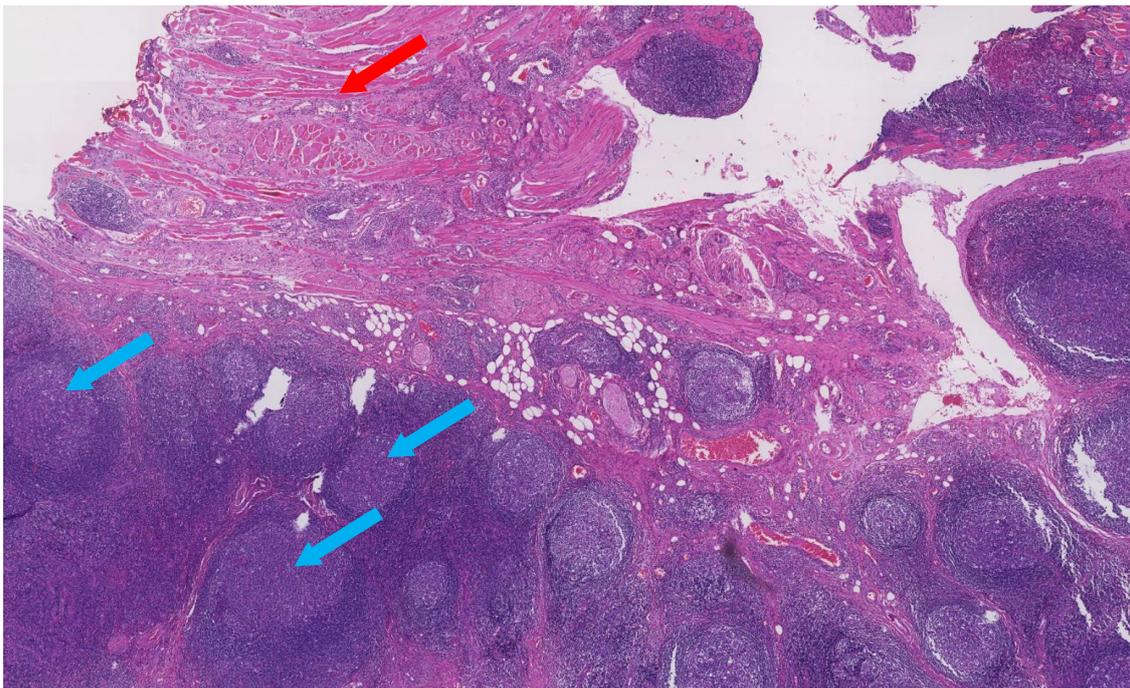

Fig. 2

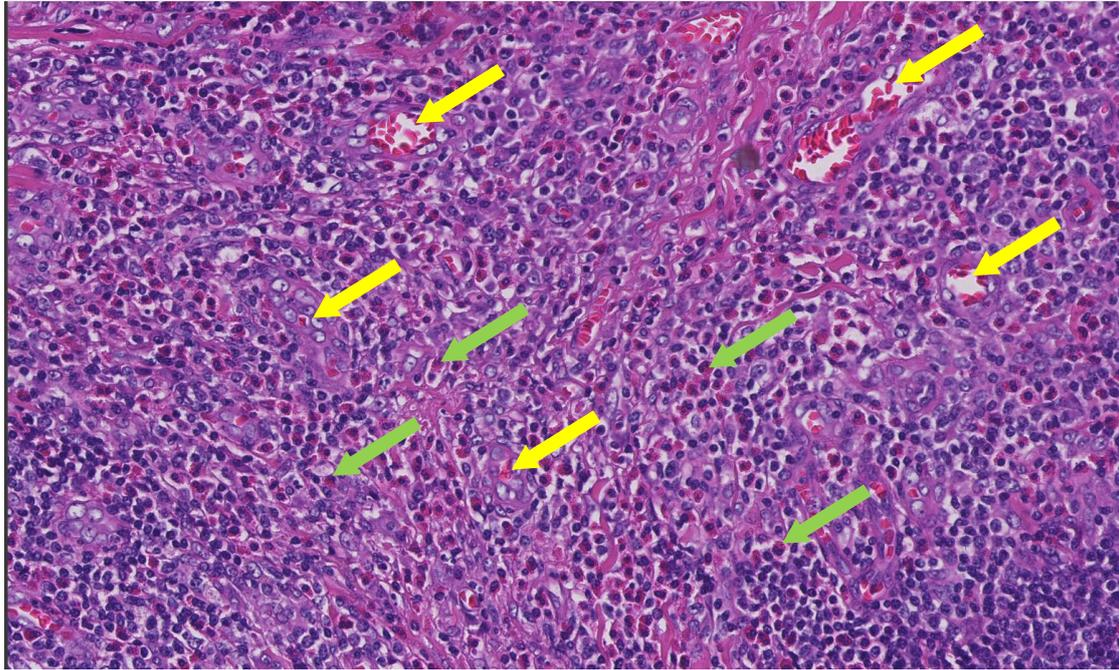

Fig. 3

