NO. 055　Castleman disease, hyaline vascular variant

➢ 低倍下可見 lymphoid follicle 較大， 且 germinal centers 有退化、消失的現象。(regressed or involuted germinal center)。 ➢ Mantle zone lymphocytes 形成同心圓狀或洋蔥狀的排列(Concentric rings of mantle zone lymphocytes) ➢ 可見大量有不成熟內皮細胞的小血管增生。 ➢ 可見淋巴結內有 fibrosis area。	重點標記： 1. Regressed germinal centers (Fig. 1,2 red ↑) 2. Concentric rings of mantle zone lymphocytes (Fig. 2 yellow lines) 3. Increased vascular proliferation (Fig. 3 blue ↑) 4. Fibrosis area (Fig. 3 green ↑)

Fig. 1

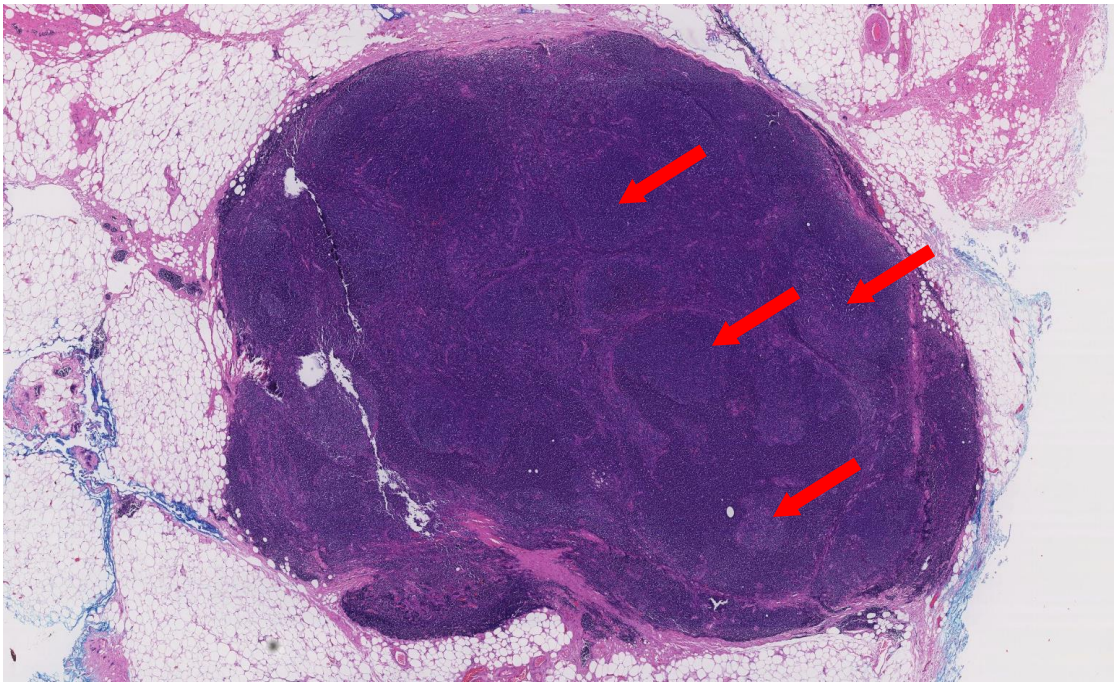

Fig. 2

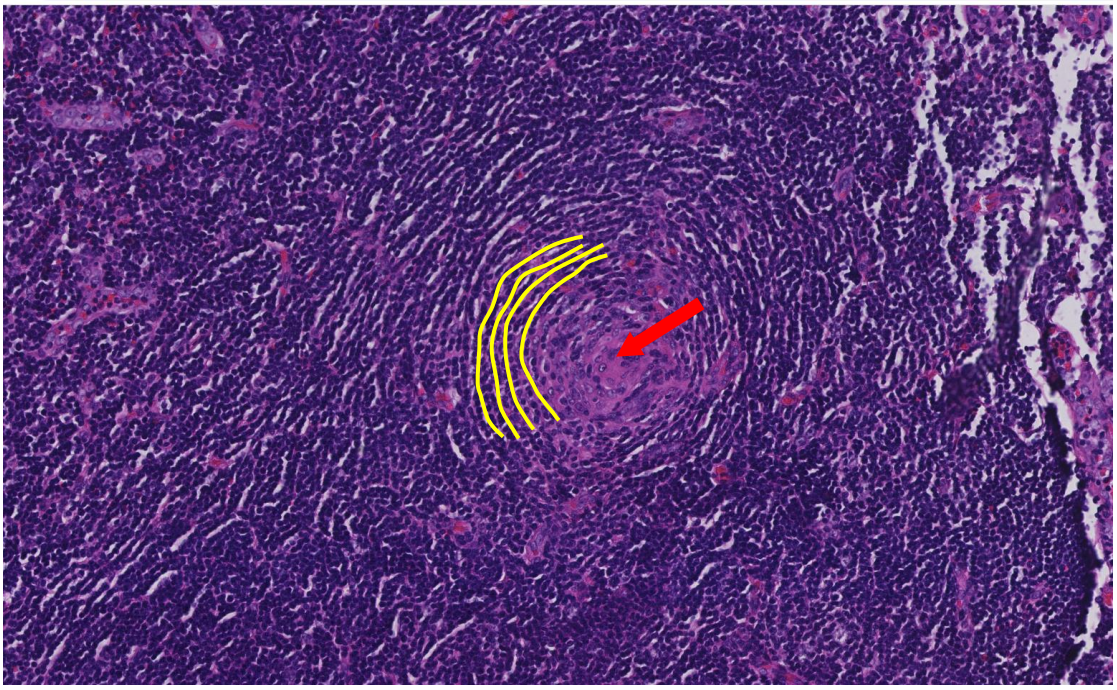
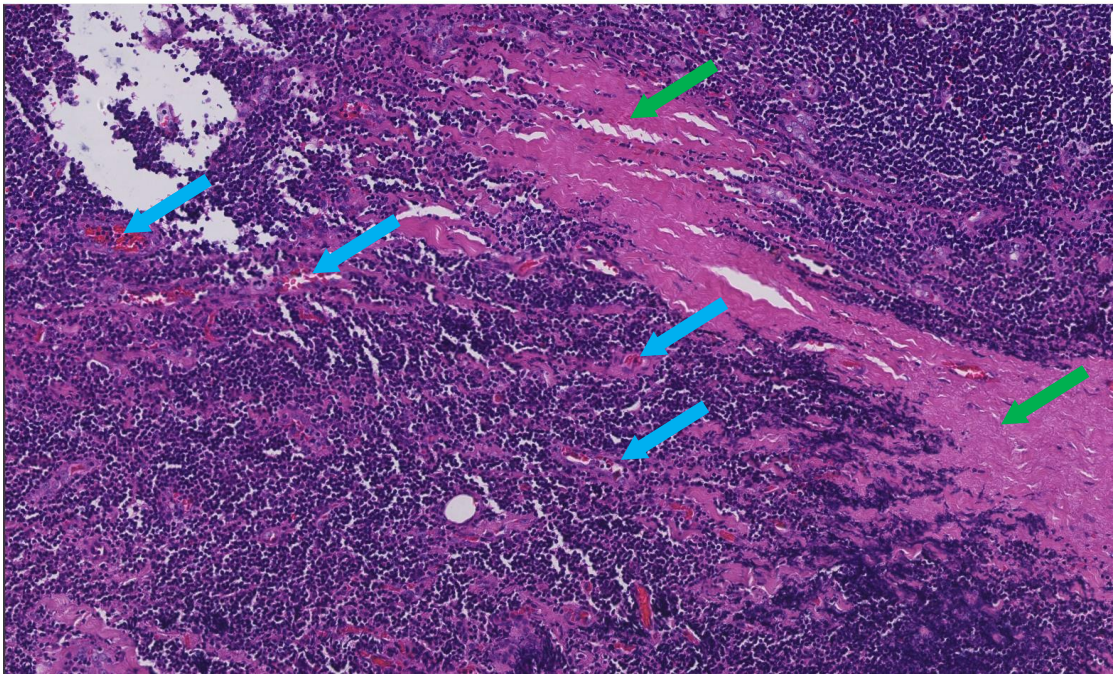
Fig. 3