

NO. 052 Syphilis

<ul style="list-style-type: none">➤ 低倍可見上皮有增生的情形 (elongated, blunt rete ridges) (Fig. 1 red ↑) ; 下方 lamina propria 裡有大量的發炎細胞 (Fig. 1 blue ↑) 。➤ 上皮內可見大量的 neutrophils (intense exocytosis of neutrophils into the epithelium) 。➤ 大量的 lymphocytes 與 plasma cells 在 lamina propria 。	<p>標記重點：</p> <ol style="list-style-type: none">1. Epithelial hyperplasia (Fig. 1 red ↑)2. Intense exocytosis of neutrophils into the epithelium (Fig. 2 red ↑)3. Perivascular inflammatory infiltrate<ul style="list-style-type: none">- Plasma cell (Fig. 3 green ↑)- Lymphocyte (Fig. 3 blue ↑)
---	--

Fig. 1

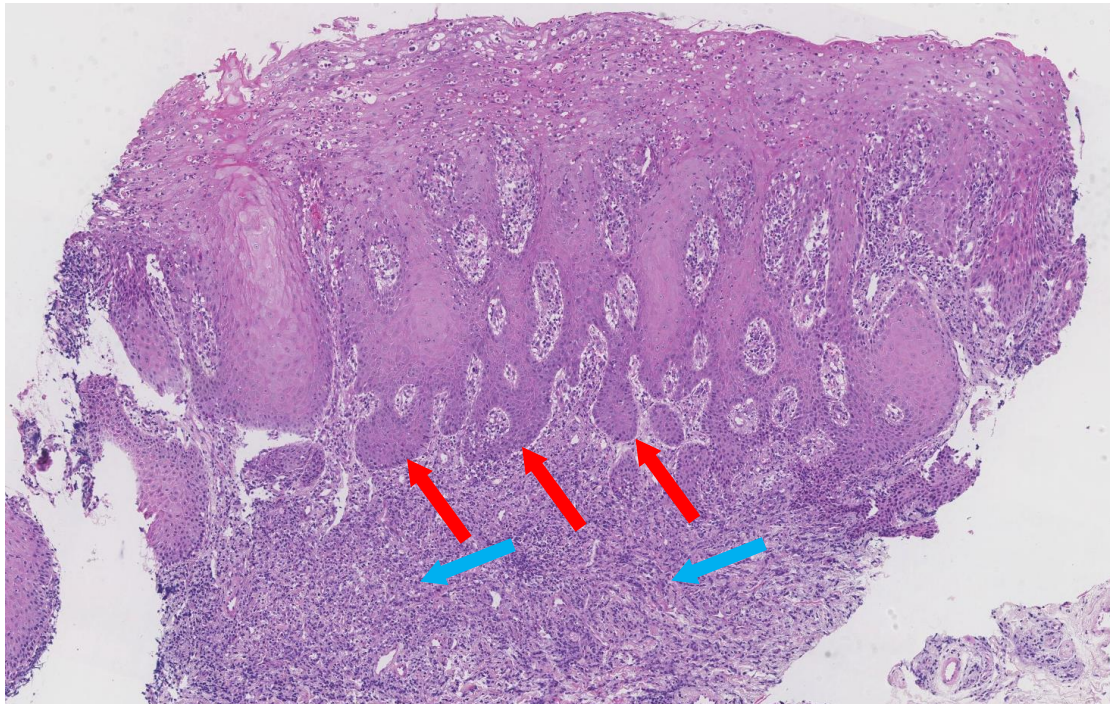

Fig. 2

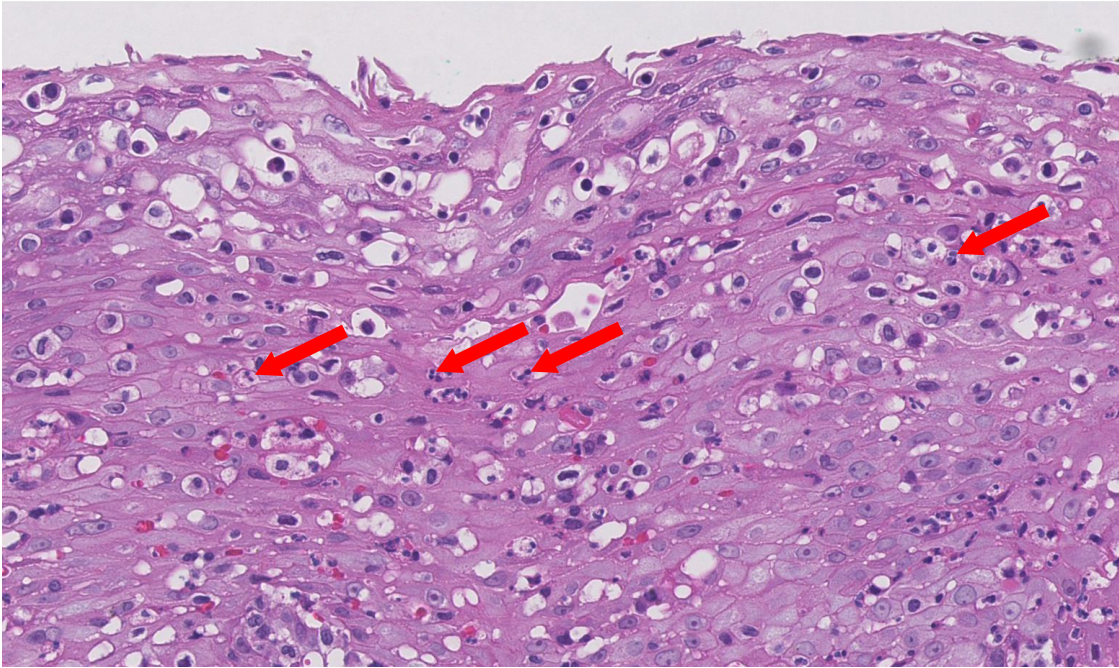

Fig. 3

