

## NO. 025 Nevus · Intra-mucosal

<ul style="list-style-type: none"><li>➤ 表皮是 stratified squamous epithelium 。</li><li>➤ 表皮下有很多 nest of nevus cell · nevus cell 為 small 、uniform nuclei 且有少量的 eosinophilic cytoplasm 。（Fig. 1&amp;2 blue ↑）</li><li>➤ Nevus cell 所分泌的 pigment （ melanin ）· 呈現黑棕色 。（Fig. 2 yellow ↑）</li></ul>	<p>標記重點：</p> <ol style="list-style-type: none"><li>1. Stratified squamous epithelium (Fig. 1 red ↑)</li><li>2. Nevus cells (Fig. 1&amp;2 blue ↑)</li><li>3. Pigments (Fig. 2 yellow ↑)</li></ol>
---	--

Fig. 1

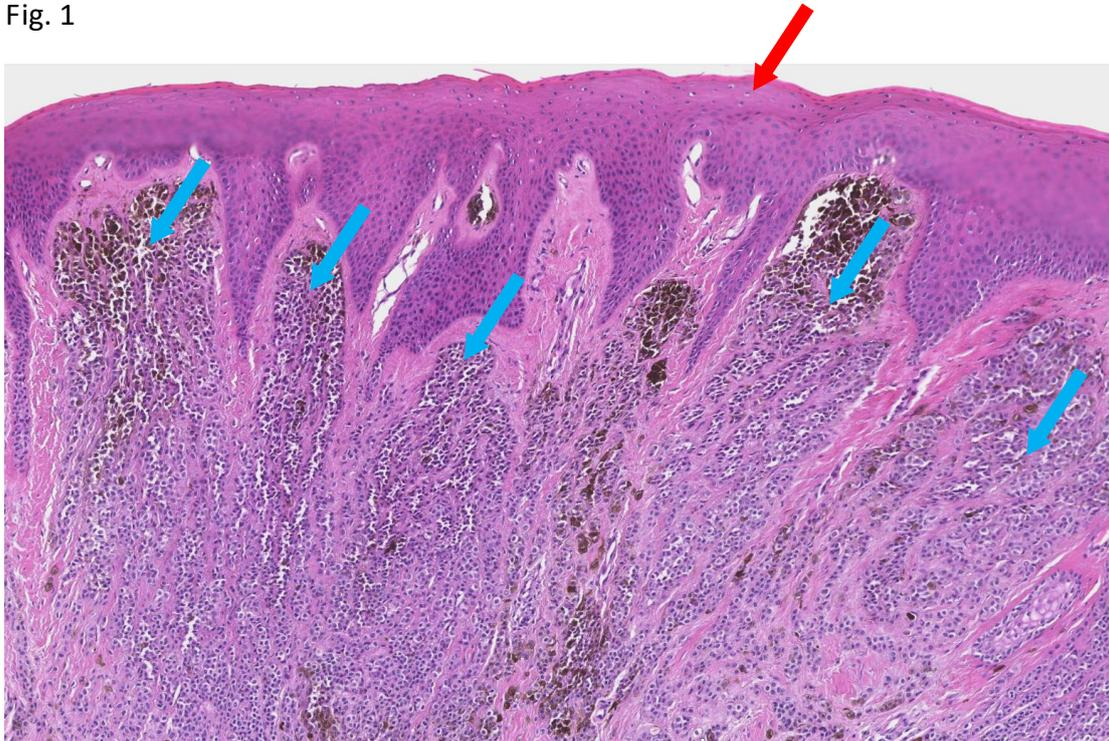

Fig. 2

