

NO. 023 Neurofibroma

➤ 表皮為 stratified squamous epithelium，往下有 well circumscribed, unencapsulated 粉紅色區域。裡頭由 spindle cells 混亂排列(haphazard arrangement)，不似 Schwannoma 平行排列。(Fig. 1 red ★) ➤ Spindle cells 具有小、濃染之波浪狀核 (wavy nuclei) (Fig. 2 yellow ↑) 並伴隨著纖細的 collagen bundles (Fig. 2 red ↑)。 ➤ 腫瘤內部夾雜小神經束(Fig. 3 green ↑)。	標記重點： 1. Spindle-shaped cell with wavy nuclei (Fig. 2 yellow ↑) 2. Nerve bundles (Fig. 3 green ↑)
--	--

Fig. 1

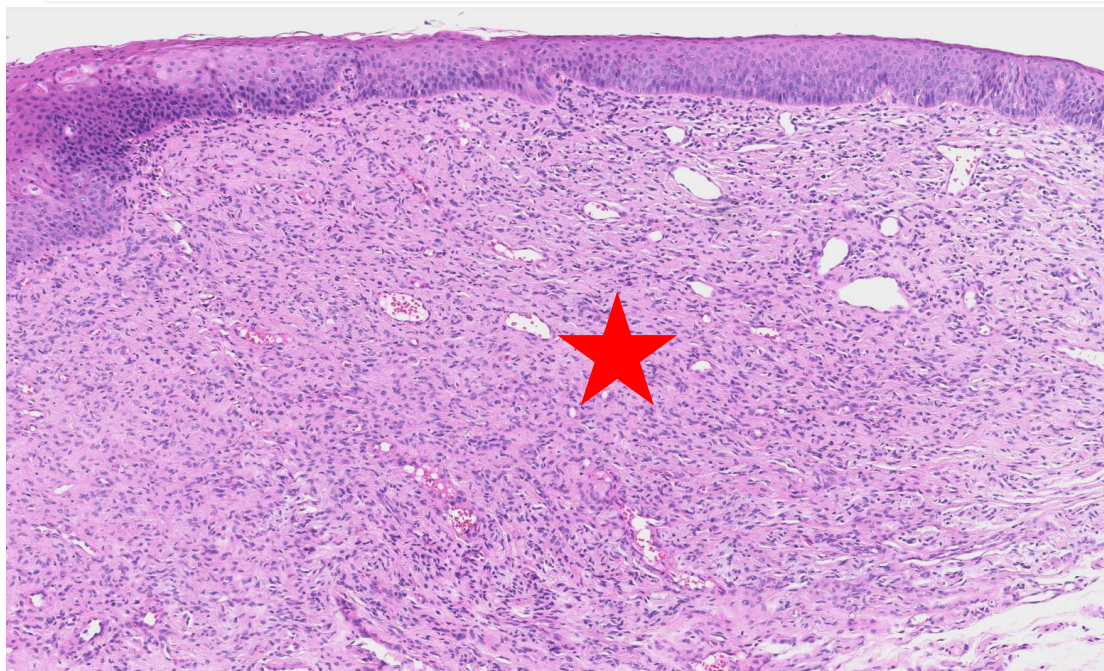

Fig. 2

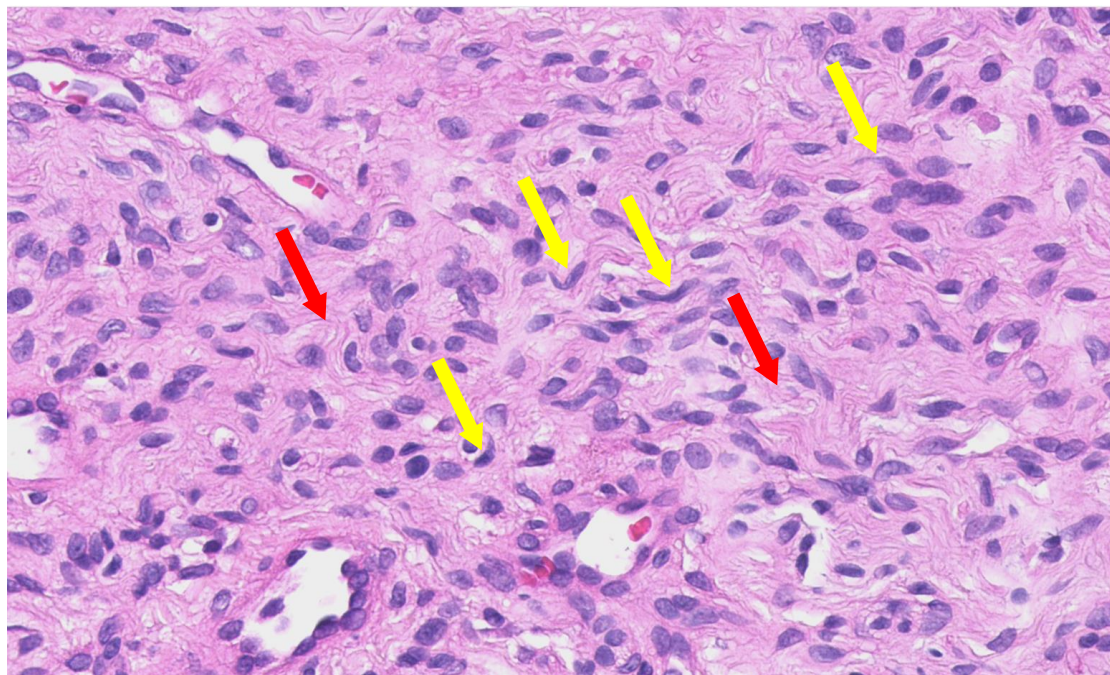

Fig. 3

