NO. 053　Kimura disease

➢ 此片並非淋巴結，周遭可見許多骨骼肌。 ➢ 低倍下可見大量 lymphoid tissue 增生，伴隨許多 follicles with germinal centers 出現。 ➢ 高倍下可見有許多新生血管，其血管壁上可見不成熟的內皮細胞。 ➢ 高倍下有大量的嗜酸性球(eosinophil)浸潤，甚至有 eosinophilic microabscess。	標記重點： 1. Follicles with germinal centers (Fig. 1 blue ↑) 2. Vascular hyperplasia (Fig. 2 yellow ↑) 3. Eosinophilic microabscesses (Fig. 2,3 green ↑) 4. Skeletal muscle bundles (Fig. 1 red ↑)

Fig. 1

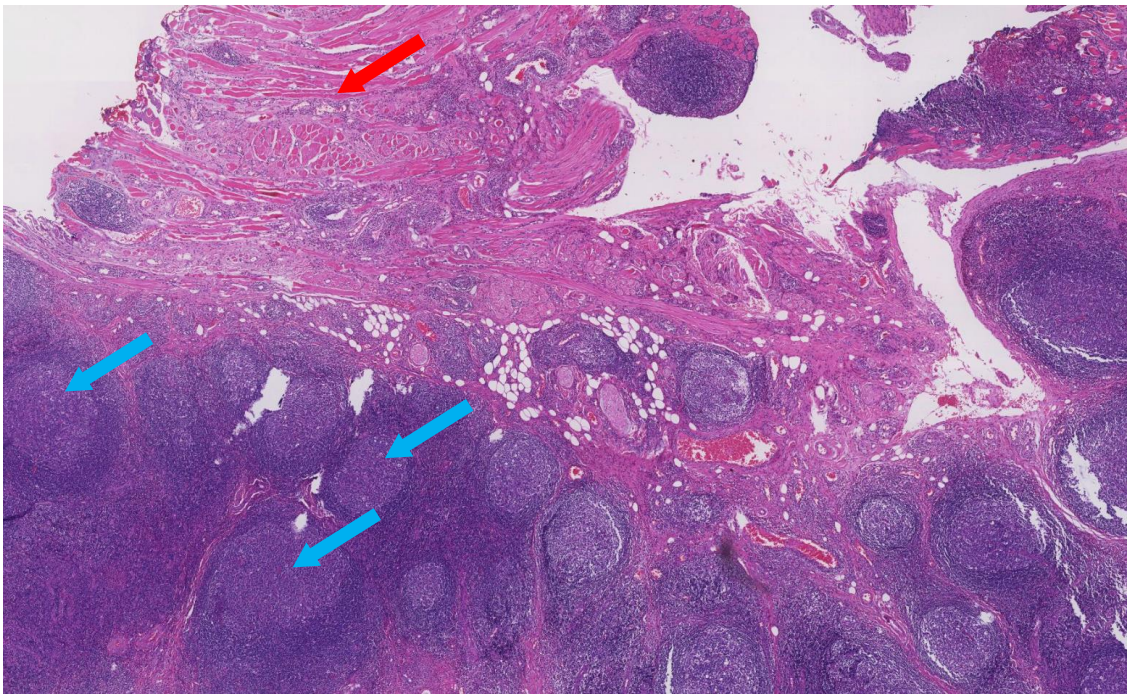

Fig. 2

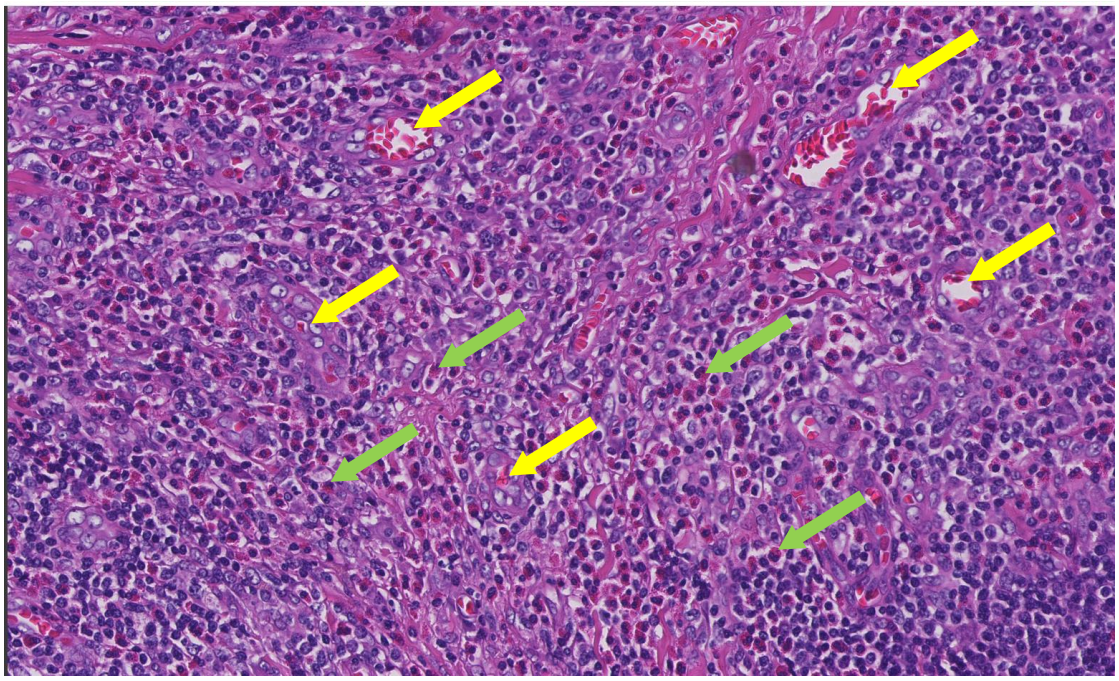
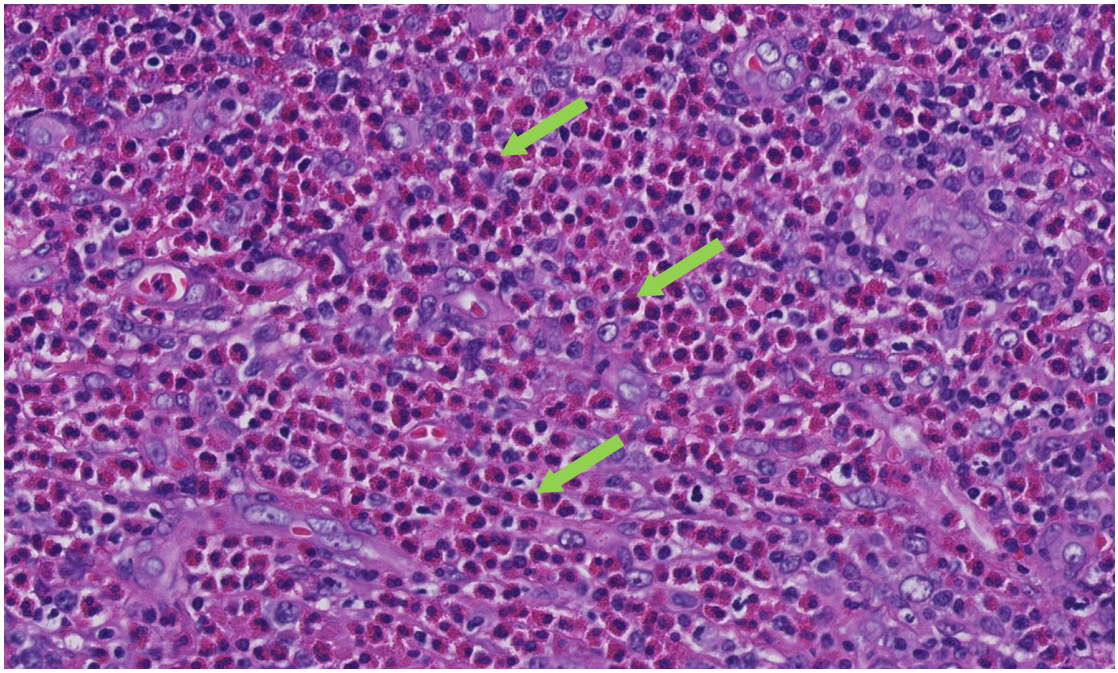
Fig. 3