

## NO. 027 Plasmacytoma/Multiple myeloma

<ul style="list-style-type: none"><li>➤ 似 lymphoma · 病灶區都是一片黑藍色 (diffuse pattern) (Fig. 1 red ★) · 是 bone marrow disorder 造成 · 但組成的細胞型態不一樣。</li><li>➤ 高倍下可見 · plasma cell 呈現多角形 · 核偏向一邊 · cytoplasm 像影子一般 · 此片的 plasma cell 型態大小不一 (pleomorphism) · 是不正常的表現 (Fig. 2&amp;3 yellow ↑)。</li></ul>	<p>標記重點：</p> <ol style="list-style-type: none"><li>1. Proliferation of plasma cells (Fig. 1 red ★)</li><li>2. Plasma cell—核不規則·偏向一側且呈 pleomorphism (Fig. 2&amp;3 yellow ↑)</li></ol>
--	--

Fig. 1

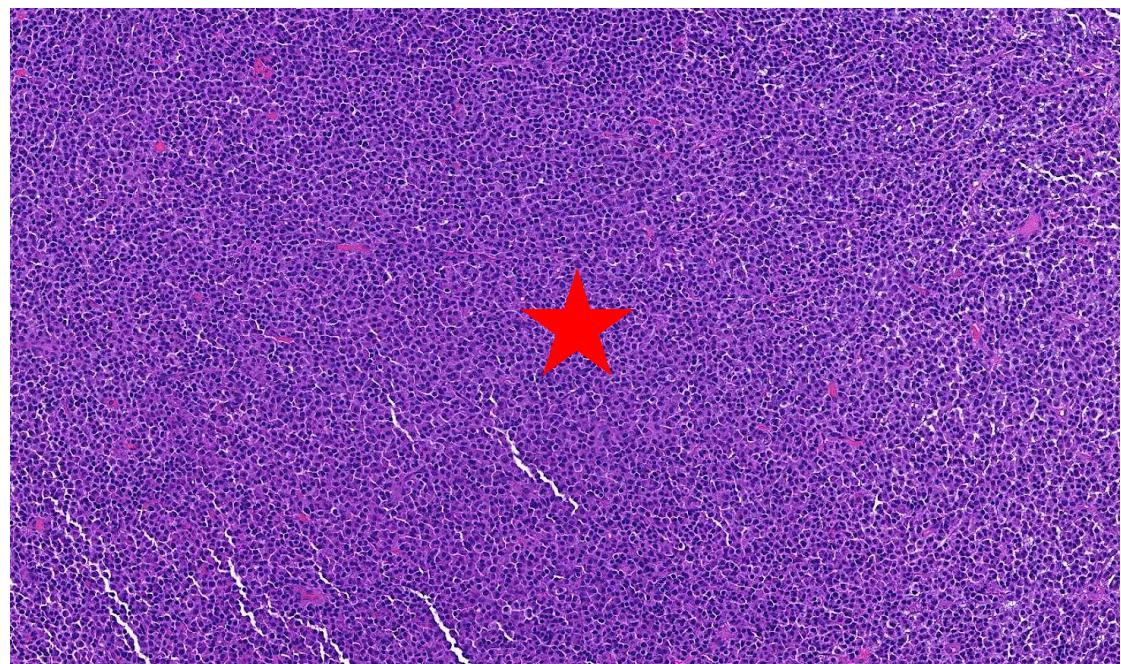

Fig. 2

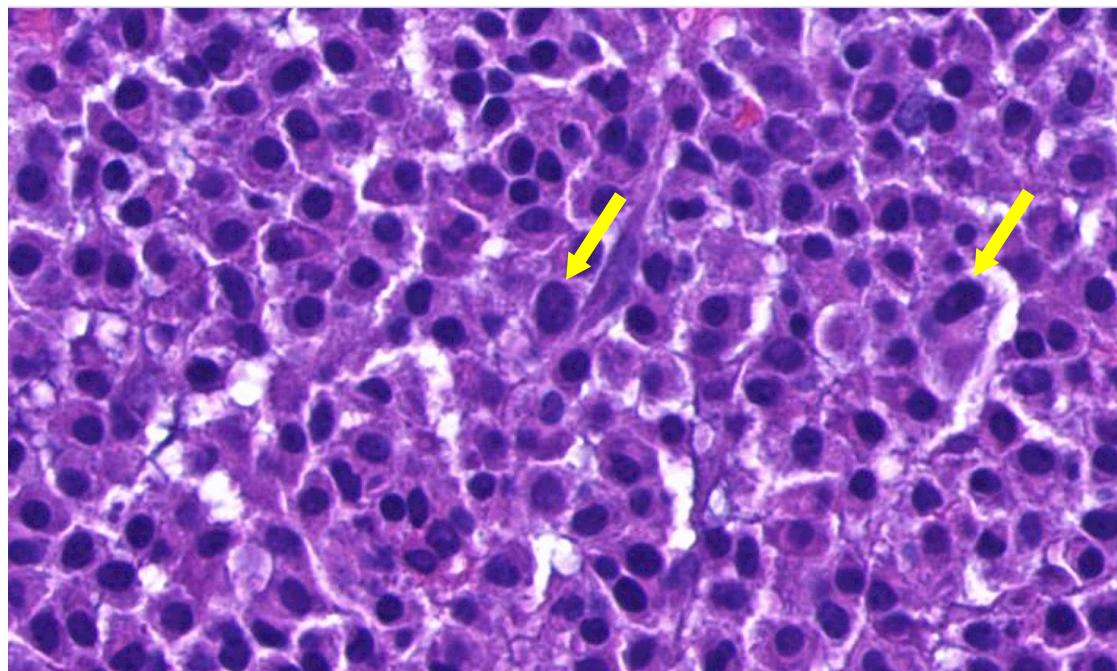

Fig. 3

