

## NO. 022 Neurofibroma

<ul style="list-style-type: none"><li>➤ 表皮為 stratified squamous epithelium · 往下有 well circumscribed, unencapsulated 粉紅色區域。裡頭由 spindle cells 混亂排列(haphazard arrangement) · 不似 Schwannoma 平行排列。(Fig. 1 red ★)</li><li>➤ Spindle cells 具有小、濃染之波浪狀核 ( wavy nuclei ) (Fig. 2 yellow ↑) 並伴隨著纖細的 collagen bundles (Fig. 2 red ↑) 。</li><li>➤ 肿瘤內部夾雜小神經束(Fig. 3 green ↑)。</li></ul>	<p>標記重點：</p> <ol style="list-style-type: none"><li>1. Spindle-shaped cell with wavy nuclei (Fig. 2 yellow ↑)</li><li>2. Nerve bundles (Fig. 3 green ↑)</li></ol>
---	--

Fig. 1

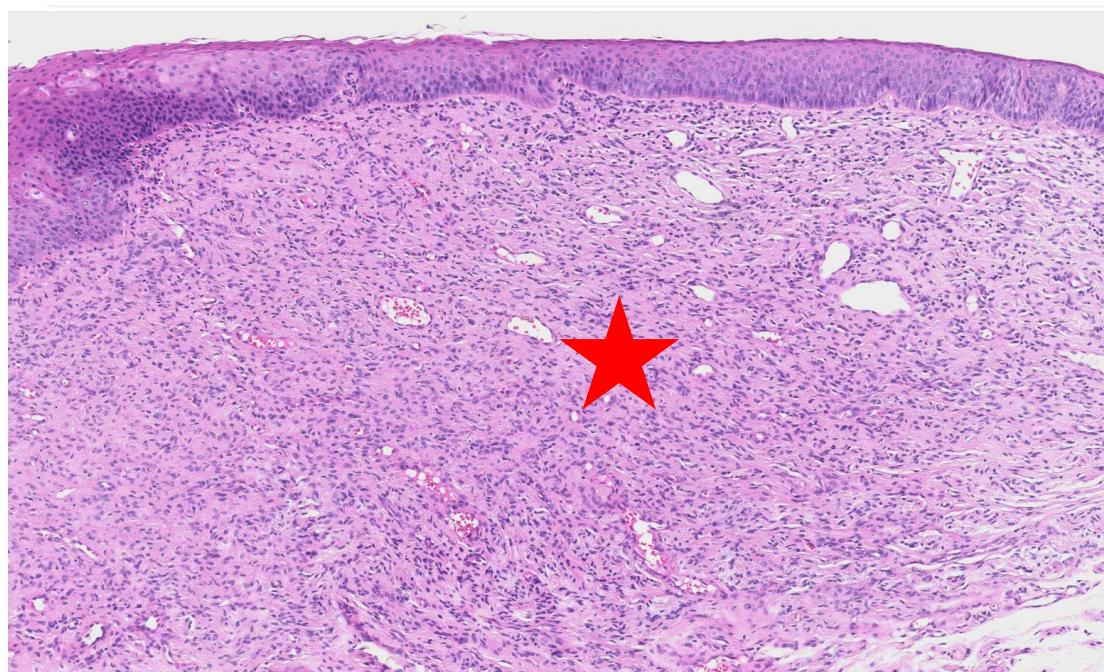

Fig. 2

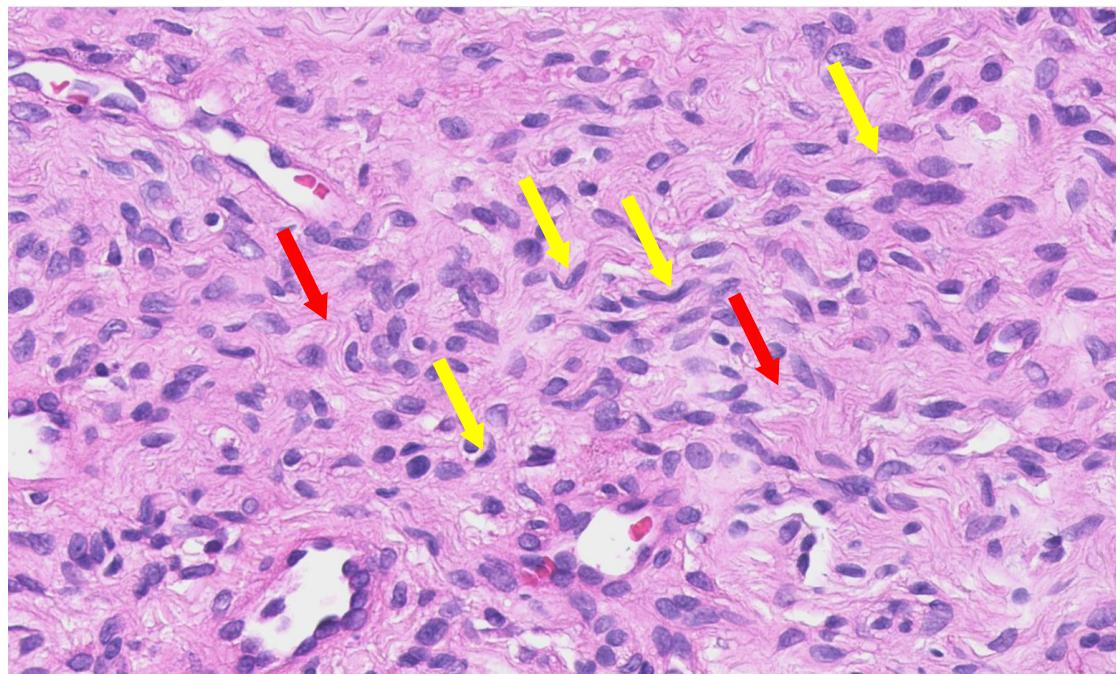

Fig. 3

