

NO. 017 Hemangioma with phlebolith, intramuscular

<ul style="list-style-type: none"> ➤ 低倍下可見大量血管於 skeletal muscle (Fig. 2&3 blue ↑) 中增生(vascular proliferation)。(Fig. 1 red ↑) ➤ 這些 fibrous connective tissue 中的血管大且呈竇狀(sinusoidal)。而同樣可看見 RBC 充滿空腔。(Fig. 2 green ↑) ➤ 圍繞這些增生血管的內皮細胞(endothelial cell)是成熟、扁平的內皮細胞。(Fig. 3 yellow ↑) ➤ 可以看到管腔內有血栓(thrombi) (Fig. 2 red ↑) 以及一些散落的鈣化物。此鈣化物呈現同心圓狀的線條 (concentric laminations) (Fig. 1 blue ↑)。 	<p>標記重點：</p> <ol style="list-style-type: none"> 1. 竇狀(blood-filled cavernous space) 血管增生 (Fig. 1 red ↑) 2. Skeletal muscle (Fig. 2&3 blue ↑) 3. RBC (Fig. 2 green ↑) 4. Small, flattened endothelial cells (Fig. 3 yellow ↑) 5. Thrombi (Fig. 2 red ↑) 6. Phlebolith (Fig. 1 blue ↑)
---	--

Fig. 1

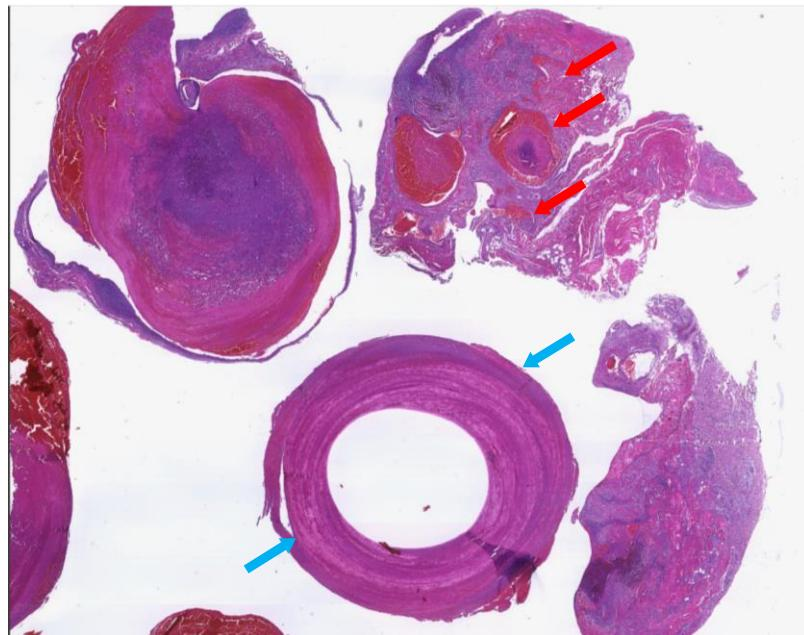

Fig. 2

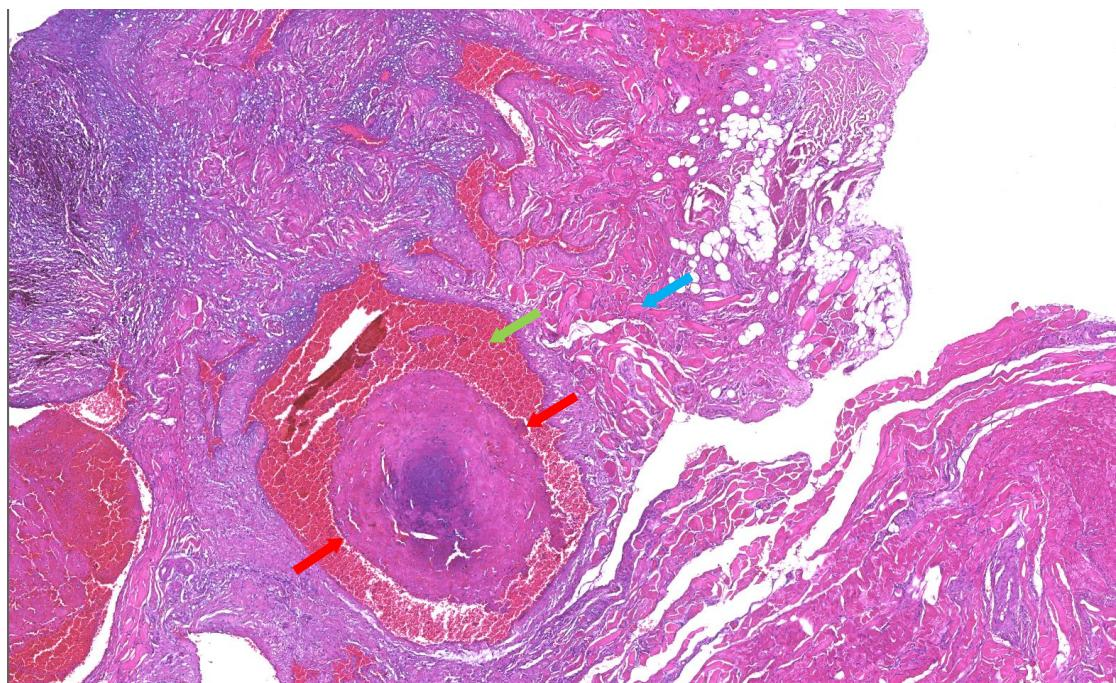

Fig. 3

